

Ultrasound imaging

Nguyen Trong Kuong

Department of Computer Science

Ex. of ultrasound images

Fetus ultrasound image



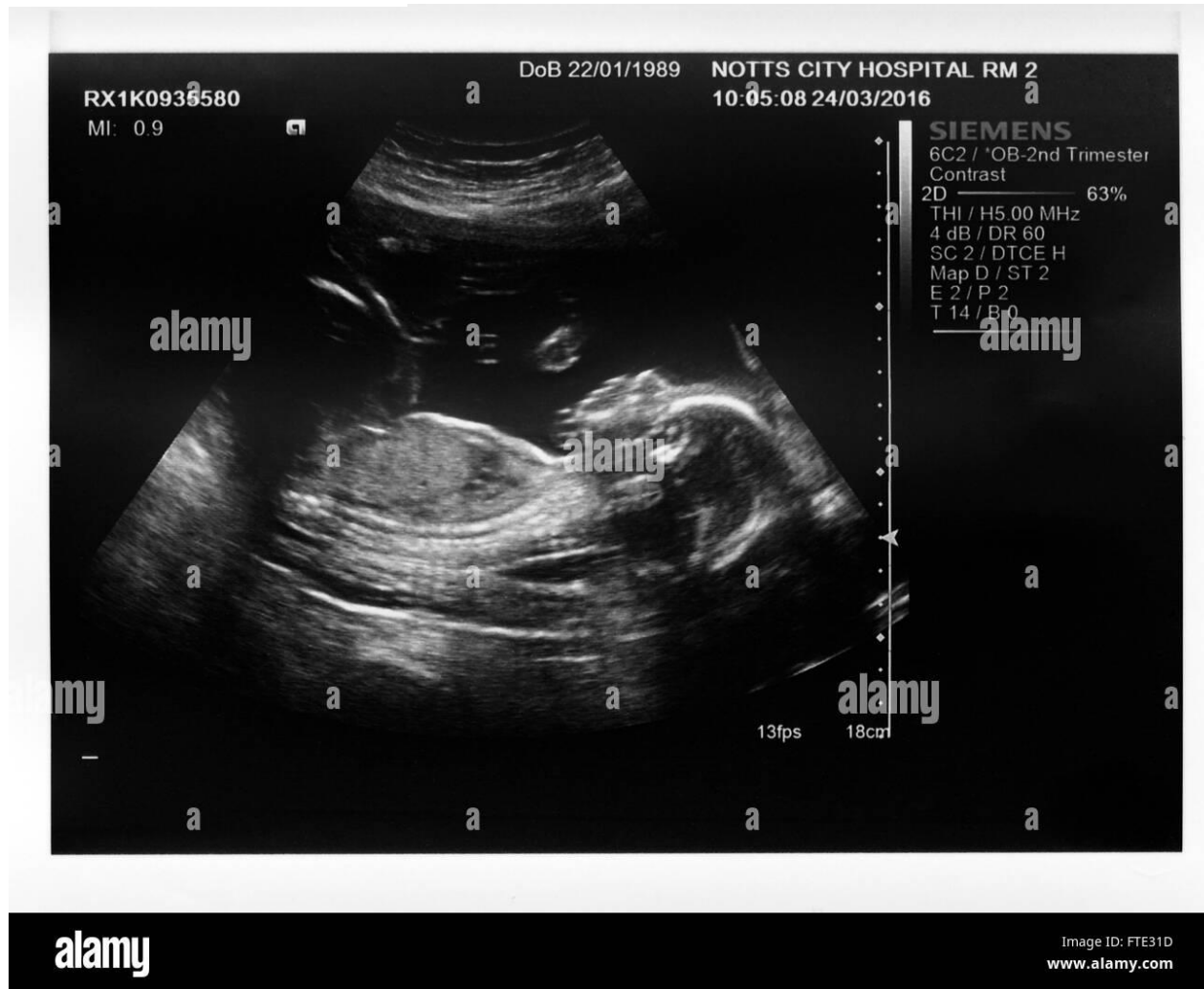

Ex. of ultrasound images

Intravascular ultrasound



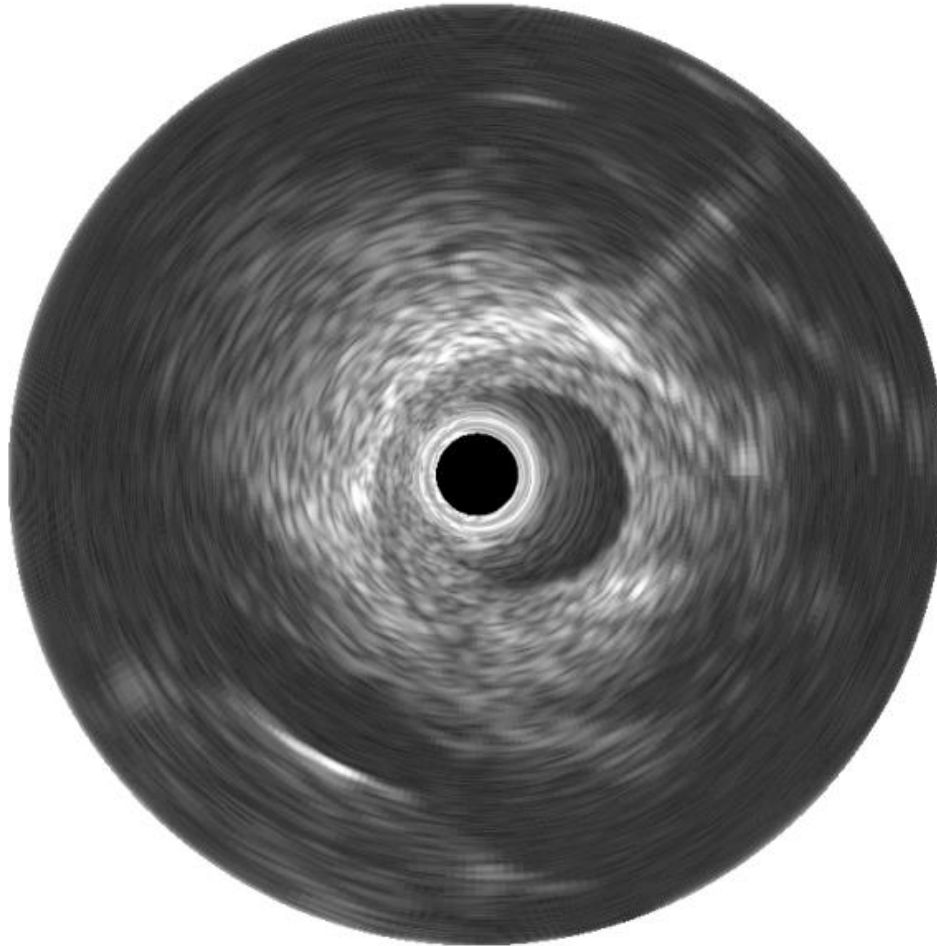

Ex. of ultrasound images

Intravascular ultrasound

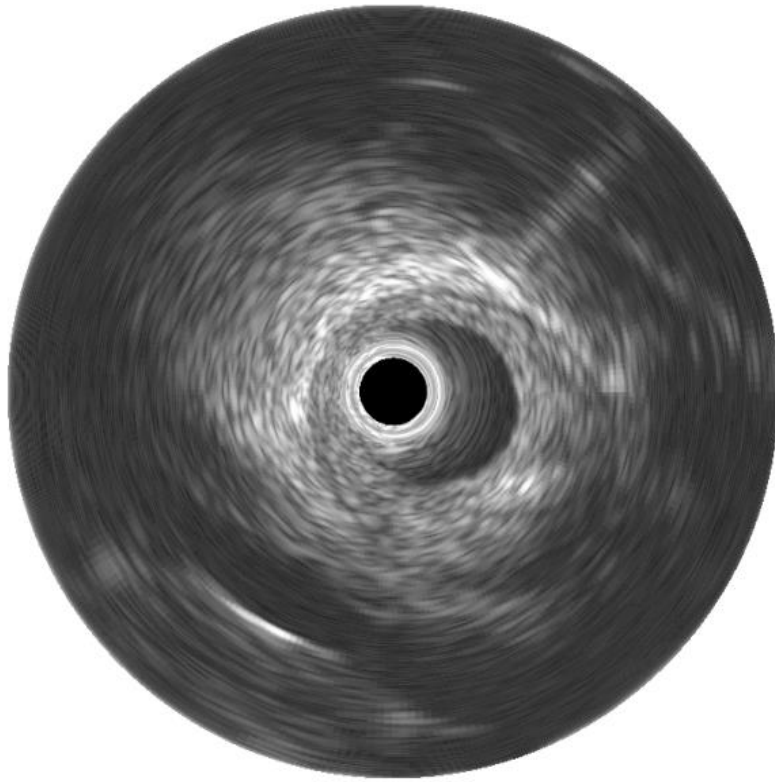

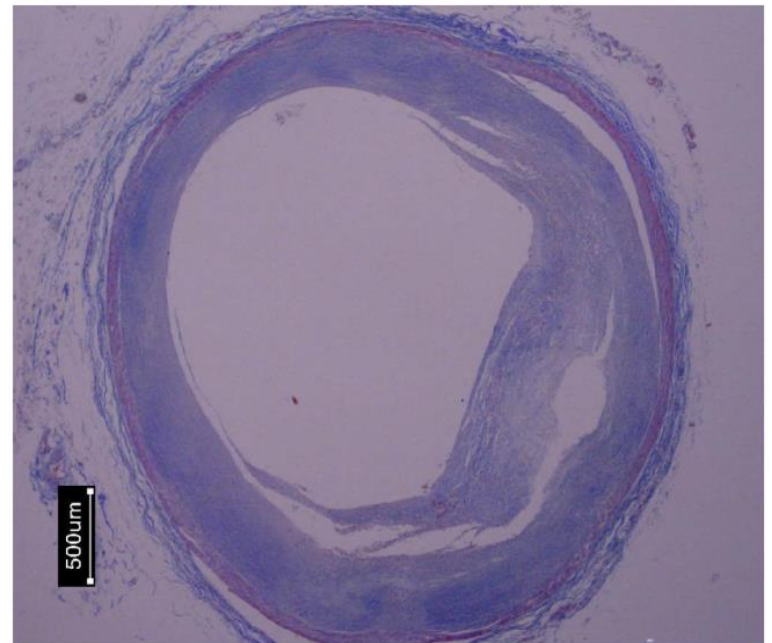

Real vessel section

IVUS imaging



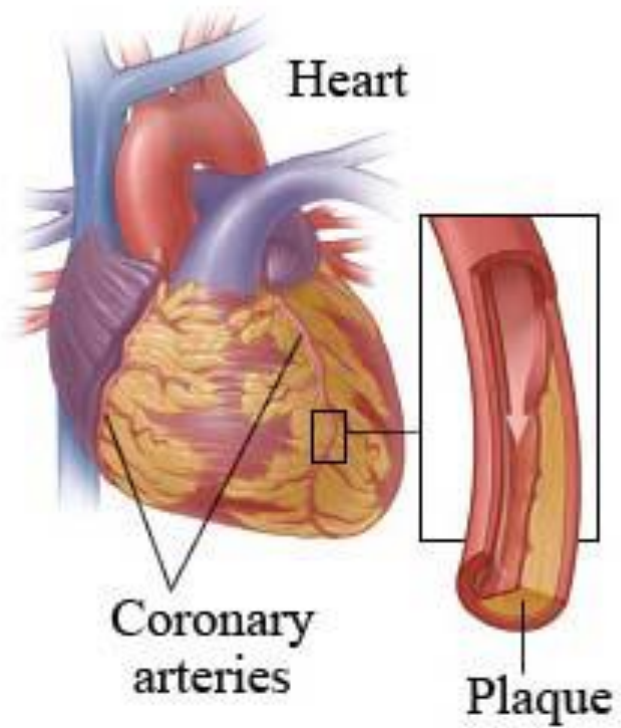

(1)

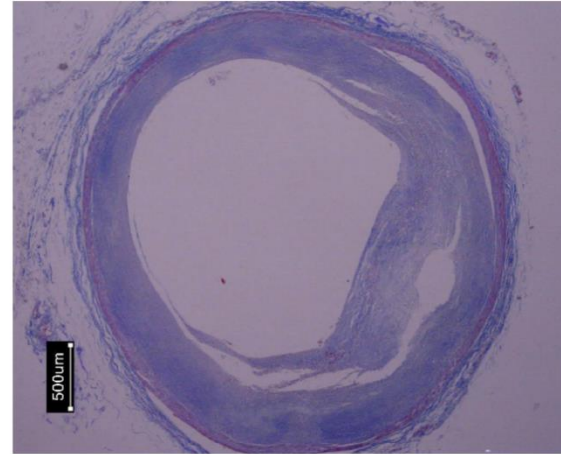

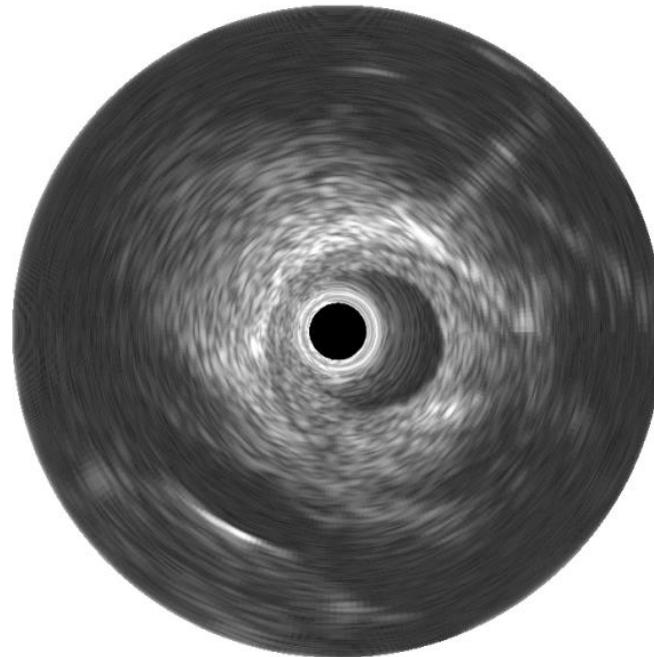

Ultrasound investigation

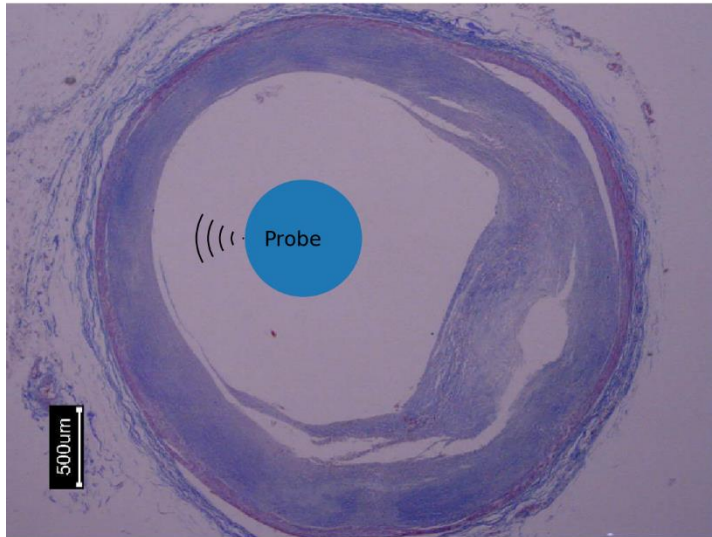

IVUS acquisition

Ultrasound investigation

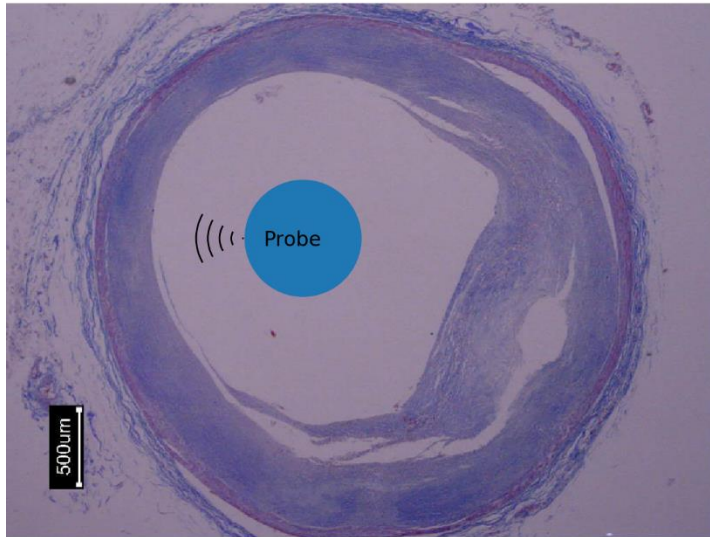

Backscattered signal

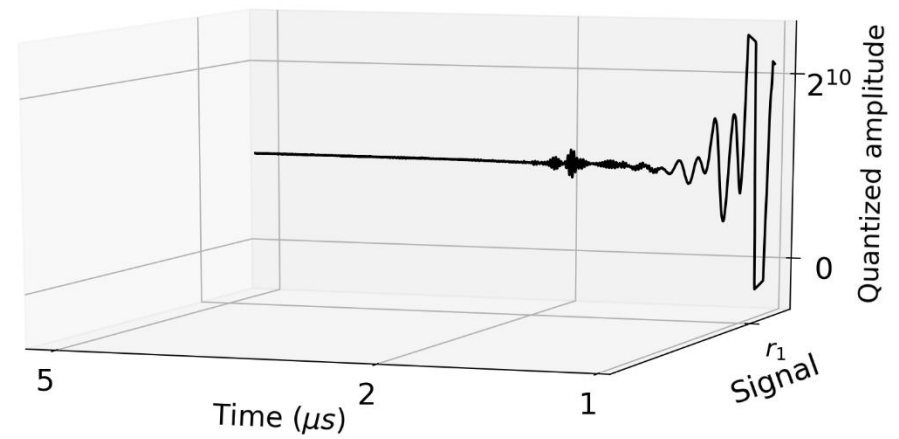

IVUS acquisition

Ultrasound investigation

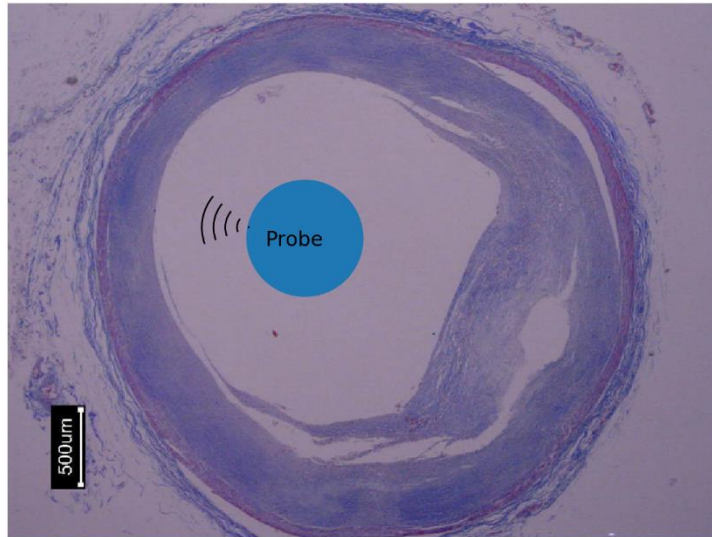

Backscattered signal

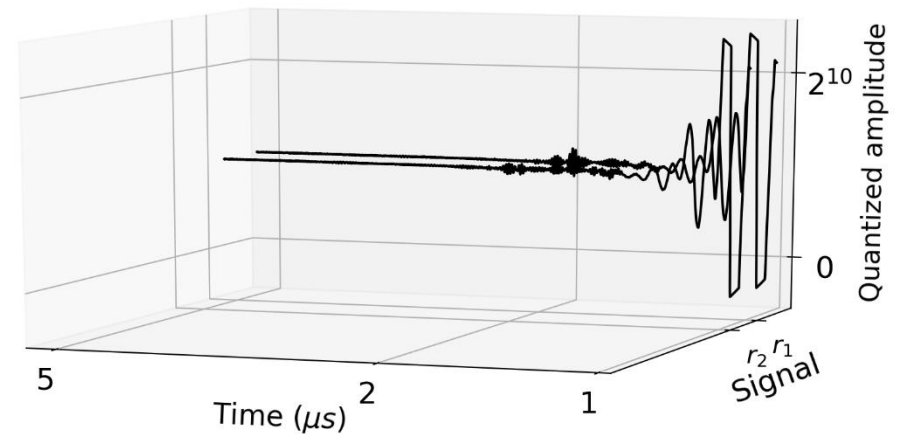

IVUS acquisition

Ultrasound investigation

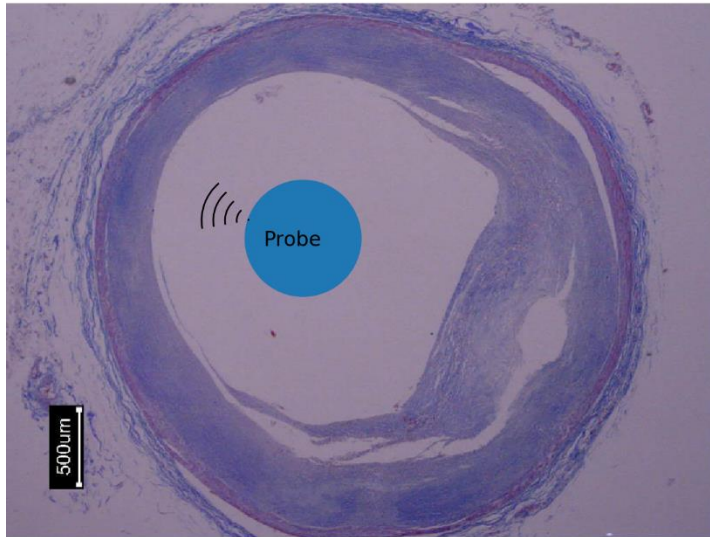

Backscattered signal

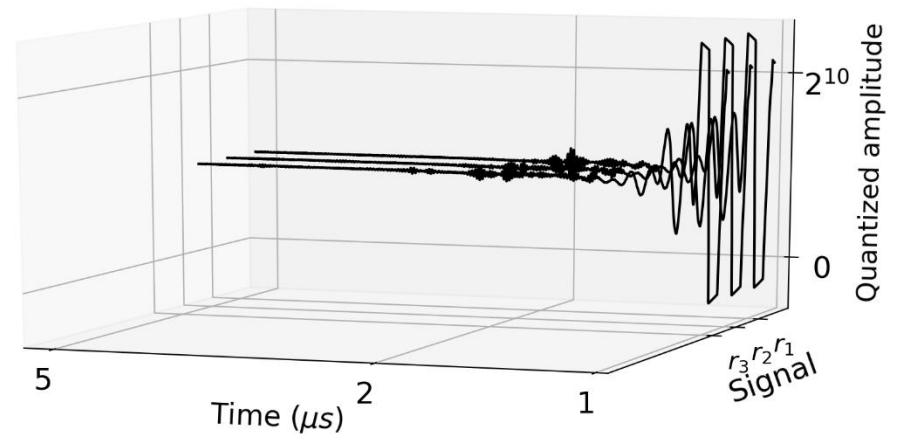

IVUS acquisition

Ultrasound investigation

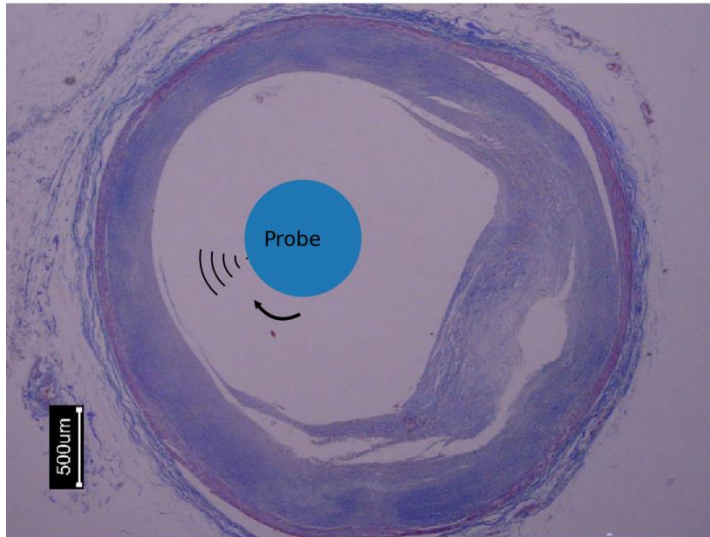

Backscattered signal

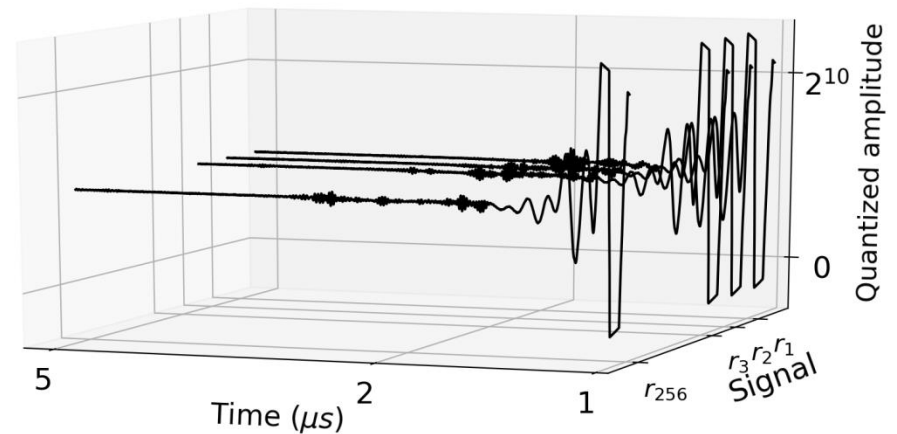

Vessel sectional imaging

Vessel cross section



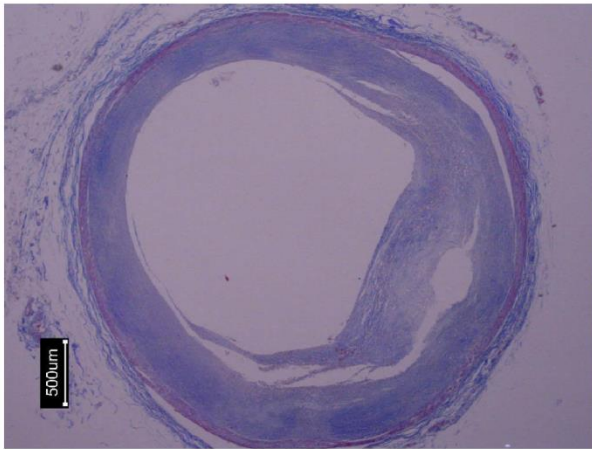

Acquired IVUS signals

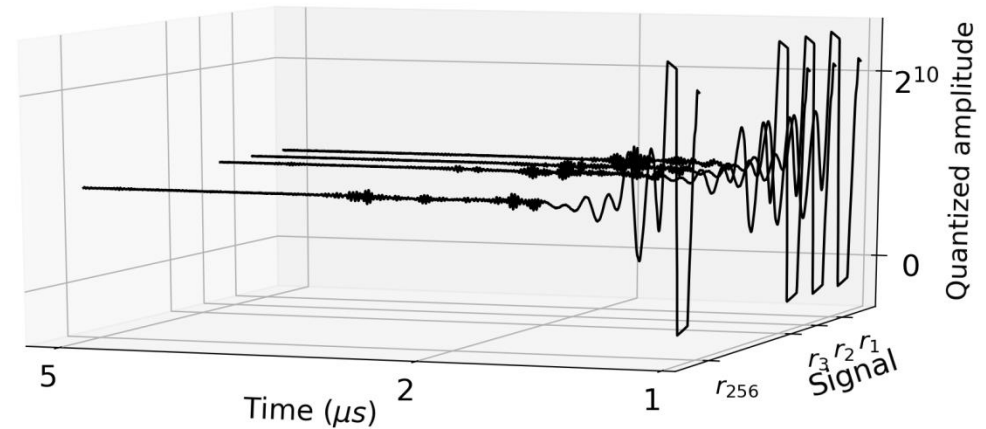

B-mode



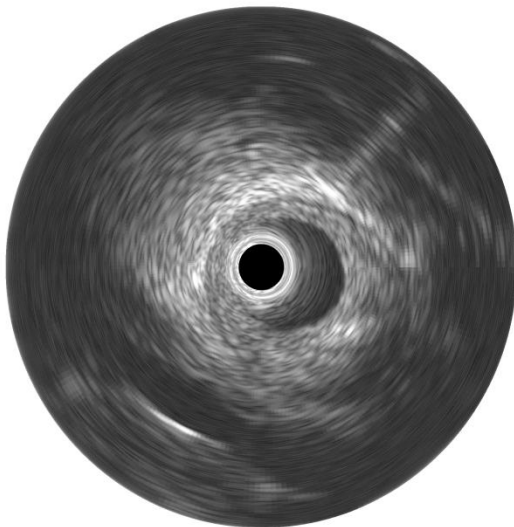

Envelope extraction

Envelops to gray intensities



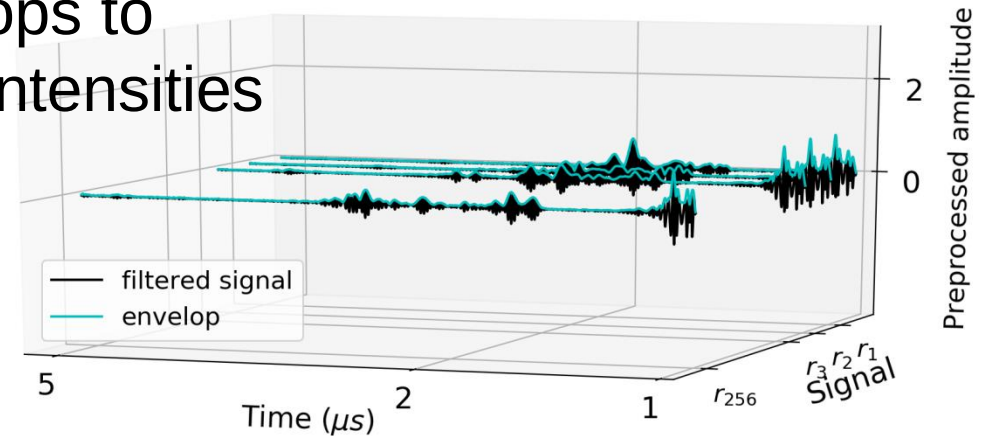

Thank you very much